ATRT-310FHTC

Clinical annotation:

Age: 6.1
Gender: Female
Location: Anterior cranial fossa
Diagnosis: Atypical teratoid rhabdoid tumor
Pre-treatment: None
Source: Surgery
Stage: -
EFS (months): -
OS (months): -

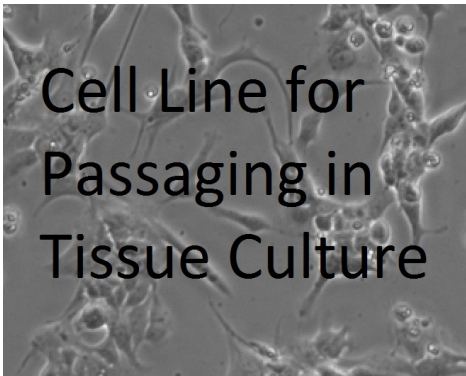

Histology of PDOX

Pathology of human tumor: -

Model information:

Mouse strain: [Cell line](#)
Site of transplantation: -
Protocol: [Olson lab tissue culture protocol](#)
Days to P0/P1/P2: -
PI: James M. Olson
Contact: [Request model at www.btrl.org](http://www.btrl.org)



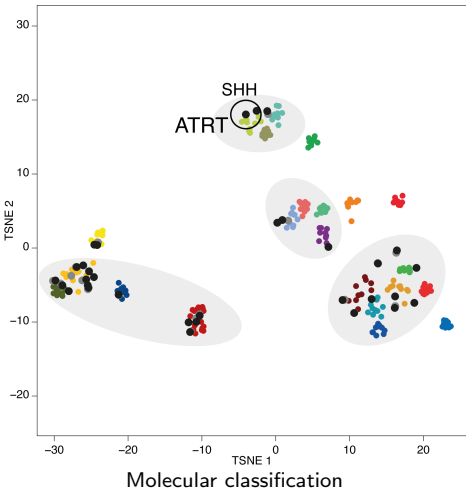

Molecular information:

Entity: Atypical teratoid rhabdoid tumor
Subgroup: SHH
Curated lesions: *SMARCB1* (focal loss)
Detailed information: [Explore molecular data in PDX explorer](#)
[Explore genomic data of pediatric PDOX cohort](#)

